



UNUSUAL CAUSE OF ABDOMINAL PAIN AND JAUNDICE IN EMERGENCY: CASE REPORT

CAUSA INUSUAL DE DOLOR ABDOMINAL E ICTERICIA EN EMERGENCIA: REPORTE DE CASO

Jessica Calcino ^{1,a}, Ricardo Ayala ^{1,a,2}, Loyda Miranda ^{1,a}

ABSTRACT

Introduction: We analyzed a young man with a history of jaundice since childhood and cholelithiasis, who presented with abdominal pain, jaundice and splenomegaly. Initially, a diagnosis of dengue was considered, because the prevalence of this disease in the patient's geographic region. However, additional testing identified hereditary spherocytosis, a genetic hemolytic disorder. The importance of considering alternative diagnoses in the face of common symptoms in emergencies is emphasized. Initial dengue-oriented management was followed by targeted treatment for hereditary spherocytosis after the diagnosis was confirmed. The result was a significant improvement in the patient. This case emphasizes the need for thorough anamnesis and meticulous diagnostic evaluation to prevent diagnostic errors and inappropriate treatment, highlighting how inherited diseases can mimic infectious conditions in complex clinical scenarios.

Keywords: Abdominal pain; Jaundice; Spherocytosis; Hereditary; Dengue. (Source: MESH-NLM)

RESUMEN

Introducción: Se analiza el caso de un joven con antecedentes de ictericia desde la niñez y colelitiasis, que presentó dolor abdominal, ictericia y esplenomegalia. Inicialmente, se consideró un diagnóstico de dengue, debido a la prevalencia de esta enfermedad en la región geográfica; sin embargo, pruebas adicionales identificaron esferocitosis hereditaria, un trastorno hemolítico genético. Se destaca la importancia de considerar diagnósticos alternativos frente a síntomas comunes en emergencias. El manejo inicial orientado al dengue fue seguido por un tratamiento dirigido para la esferocitosis hereditaria tras confirmarse el diagnóstico, lo que resultó en una mejora significativa del paciente. Con este caso, se enfatiza la necesidad de una anamnesis profunda y evaluación diagnóstica meticulosa para prevenir errores diagnósticos y tratamientos inadecuados; se subraya cómo las enfermedades hereditarias pueden mimetizar condiciones infecciosas en escenarios clínicos complejos.

Palabras clave: Dolor abdominal; Ictericia; Esferocitosis hereditaria; Dengue. (Fuente: DeCS- BIREME)

¹ Hospital Edgardo Rebagliati Martins, Servicio de Emergencia. Lima, Peru.

² Universidad Privada Norbert Wiener; Universidad Nacional de Piura. Lima, Peru.

^a MD, Specialist in Emergency and Disaster Medicine.

Cite as: Calcino J, Ayala R, Miranda L. Unusual cause of abdominal pain and jaundice in emergency: Case report. Rev Fac Med Hum. 2024; 24(4):243-249. doi:10.25176/RFMH.v24i4.6531

Journal home page: <http://revistas.urp.edu.pe/index.php/RFMH>

Article published by the Journal of the Faculty of Human Medicine of the Ricardo Palma University. It is an open access article, distributed under the terms of the Creative Commons License: Creative Commons Attribution 4.0 International, CC BY 4.0 (<https://creativecommons.org/licenses/by/4.0/>), which allows non-commercial use, distribution and reproduction in any medium, provided that the original work is duly cited. For commercial use, please contact revista.medicina@urp.edu.pe





INTRODUCTION

Abdominal pain has consistently remained the most frequent main complaint in emergency departments, accounting for between 7.1% and 8.8% of emergency visits annually⁽¹⁾. In a private facility in Lima, Peru, abdominal pain represents the second most common reason for emergency consultation, constituting up to 13% of all visits⁽²⁾. This symptom, often associated with gastrointestinal pathologies, can also indicate more severe and less common conditions, such as hereditary spherocytosis (HS), a hemolytic anemia that requires a meticulous differential diagnostic approach⁽³⁾.

CLINICAL CASE

Hereditary spherocytosis is a genetic disease that affects the red blood cell membrane, usually inherited in an autosomal dominant manner. Affected individuals often present with anemia, jaundice, and splenomegaly. During stress situations, such as infections, even mild cases can worsen and lead to hemolytic crises⁽⁴⁾.

This report highlights a case of HS characterized by unusual abdominal pain, illustrating the importance of considering atypical diagnoses in emergency medicine. Abdominal pain is often mistakenly attributed to common causes without thorough analysis, which could reveal rarer but significant underlying pathologies. The objective is to examine a case of HS presenting as abdominal pain in the emergency department and to emphasize the need for a broader differential diagnosis. Additionally, it aims to raise awareness of the importance of considering and diagnosing rare conditions that can mimic more common ones in emergency situations.

A case is presented of a young male patient from a dengue-endemic area who was admitted to the emergency room with abdominal pain, jaundice, and splenomegaly. The combination of symptoms and geographical location initially suggested other diseases, but the final diagnosis was hemolytic crisis in HS. This case underscores the need for a detailed medical history and careful interpretation of laboratory tests and imaging studies to avoid misdiagnosis and

inappropriate treatments.

CLINICAL CASE

A 22-year-old male patient with a history of jaundice and dark urine since childhood, and gallstones diagnosed in 2021; the patient's mother also has a history of jaundice and dark urine, both without a diagnosis. The patient has no surgical history, denies drug use, exposure to toxic substances, or rodent bites.

The clinical picture is characterized by fever, nausea, vomiting, and diarrhea seven days before admission to the emergency room; subsequently, he presented with diffuse moderate abdominal pain, mainly localized in the right upper quadrant and epigastrium, colicky in nature; low back pain and dyspnea. On physical examination, jaundiced and pale skin was observed, with abdominal pain predominantly in the right hypochondrium, negative Murphy's sign, and no peritoneal signs. The laboratory workup showed leukocytosis, anemia, thrombocytopenia, alanine aminotransferase 874 U/L, aspartate aminotransferase 1785 U/L, alkaline phosphatase 485 U/L, total bilirubin 4.15 mg/dl, direct bilirubin 1.77 mg/dl, lactate dehydrogenase 2647 U/L. The abdominal ultrasound described hepatosplenomegaly, a distended gallbladder with thickened and edematous walls of up to 6 mm, with a stone of approximately 25 mm inside and perivesicular fluid, a portal vein of 8 mm, and a common bile duct of 6.5 mm. The test for dengue was negative: NS1 antigen non-reactive, IgM non-reactive, IgG non-reactive; direct Coombs test negative, no parasitic forms observed in the thick blood smear, haptoglobin 10 mg/dl, reticulocytes 5.9%. Finally, the peripheral blood smear showed 40% spherocytes, and the IgM for dengue by ELISA method was positive.

A timeline is presented (Figure 1), showing the main symptoms and laboratory results performed as part of the differential diagnosis.

Based on the patient's clinical presentation and laboratory findings (Table 1), this case corresponds to a patient with hereditary spherocytosis who presented with a hemolytic crisis; the trigger was a viral dengue infection.



A coronal section contrast-enhanced CT image is attached (Figure 2). The patient's evolution was favorable; he was treated with fluids (0.9% NaCl),

analgesics, folic acid, transfusion support, and empirical antibiotic coverage, which was discontinued on the fifth day.

Table 1. Laboratory results.

COMPLETE BLOOD COUNT					VIRAL PANEL		
		Day 1	Day 3	Day 4	Dengue	Day 2	AG NS1: Non-reactive, IgM: Non-reactive, IgG: Non-reactive (immunochromatography method)
Leukocytes	K/ul	18200	14140	10160		Day 2	Dengue IgM antibody POSITIVE (ELISA method)
Neutrophils	K/ul	8540	6500	5880	HIV	Day 7	HIV 1 2 p24: 0.18
Lymphocytes	K/ul	9420	3930	1016	HEP B	Day 7	Hepatitis B surface antigen 0.13, Hepatitis B anti-core antibody 0.11
Hemoglobin	g/dL	6.8	8.3	6.8	HEP C	Day 7	Hepatitis C antibody 0.08
Hematocrit	%	19.9	23.4	19.2	HTLV	Day 7	HTLV 1-2 antibody 0.11
MCV	fL	98.2	91.4	91	CMV	Day 12	Cytomegalovirus IgG antibody 216.8 UA/mL reactive, Cytomegalovirus IgM antibody 0.12 non reactive
MCHC	g/dL	34.2	35.5	35.4	HERPES 1	Day 12	Herpes 1 IgM 1.782 negative, Herpes 1 IgG 34.57 positive
MCHC/MCV		0.35	0.39	0.39	HERPES 2	Day 12	Herpes 2 IgM 1.87 negative, Herpes 2 IgG 16.58 positive
RDW	%	19.9	20.4		TOXOPLASMA	Day 12	Toxoplasma gondii IgG antibody 12.9 reactive, Toxoplasma gondii IgM antibody 0.08 non reactive
Platelets	K/ul	52000	55000	49000			
Reticulocytes	%			5.9%			
Haptoglobin	mg/dl			10			
Peripheral blood smear			Spherocytes	40%			
Osmotic fragility test			Normal				
PERFIL HEPÁTICO Y BIOQUÍMICO					BACTERIAL PANEL		
		Day 1	Day 3		SYPHILIS	Day 6	Anti- <i>Treponema pallidum</i> antibody (chemiluminescence test) 1.81, RPR reactive
AST	U/L	1785	630		BLOOD CULTURE	Day 7	Negative
ALT	U/L	874	485		URINE CULTURE	Day 9	Negative
TB/DB	mg/dl		3.89/2.1		URINALYSIS	Day 9	pH 7.5, density 1.015, urobilinogen 1+, leukocytes 0-3/hpf, red blood cells 0-2/hpf
Alkaline Phosphatase	U/L		479				
Glucose	mg/dL	86			PARASITOLOGY		
Urea	mg/dl	33.8			THICK BLOOD SMEAR	Day 3	No parasitic forms observed.
Creatinine	mg/dl	0.64					
Sodium	mmol/L	140			IMMUNOLOGICAL PANEL		
Potassium	mmol/L	4.27			DIRECT COOMB	Day 2	Negative
Procalcitonin	mmol/L		0.91		DIRECT COOMB	Day 3	Positive 1+ (after starting antibiotics)
LDH	U/L		2647		Direct human antiglobulin test (monospecific)		Monospecific anti IGG 1+
Lipase	U/L		108				Monospecific anti IGA
Amylase	U/L		78				Monospecific anti IGM -
							Monospecific anti C3C
COAGULATION PROFILE							Monospecific anti C3D -
Fibrinogen	mg/dl		305.74				
aPTT	sec		12.35				
PT	sec		42.71				
TT	sec		41.05				

MCV: Mean Corpuscular Volume, MCH: Mean Corpuscular Hemoglobin, MCHC: Mean Corpuscular Hemoglobin Concentration, RDW: Red Cell Distribution Width, AST: Aspartate Aminotransferase (TGO), ALT: Alanine Aminotransferase (TGP), LDH: Lactate Dehydrogenase, TB: Total Bilirubin, DB: Direct Bilirubin, IB: Indirect Bilirubin, ALP: Alkaline Phosphatase, PT: Prothrombin Time, aPTT: Activated Partial Thromboplastin Time, TT: Thrombin Time, CMV: Cytomegalovirus, RPR: Rapid Plasma Reagin.



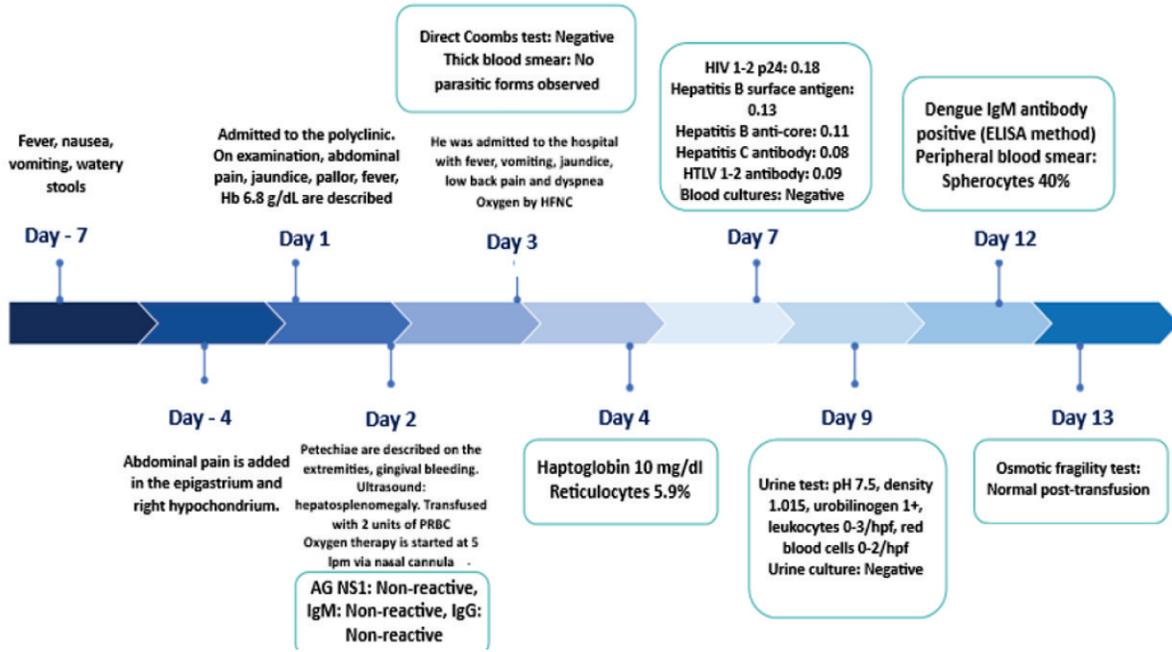

Figure 1. Timeline. Day 1 corresponds to the first medical intervention.

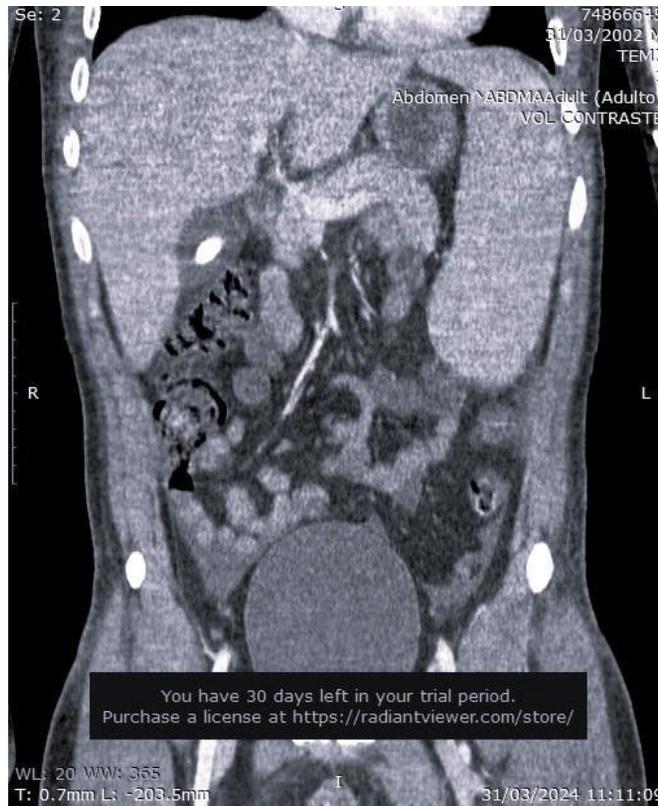

Figure 2.

DISCUSSION

This patient presented with clinical signs of an underlying hemolytic disease characterized by anemia, jaundice, splenomegaly, and cholelithiasis, a finding frequently observed in cases of chronic hemolysis. A review of the literature suggests that these symptoms indicate hereditary spherocytosis, a condition where red blood cell protein abnormalities are observed. Laboratory findings, including variable hemoglobin (Hb) levels, an increase in reticulocyte count and spherocytes, and elevated total serum bilirubin, reinforce this diagnosis. These symptoms and laboratory findings are consistent with those reported in the literature, where most patients exhibit an autosomal dominant inheritance pattern and clinical manifestations similar to other family members⁽⁵⁾.

The patient in this study meets the diagnostic criteria for hereditary spherocytosis, strongly suggesting this diagnosis in his case. During the differential diagnosis process, it is crucial to rule out other extravascular hemolytic anemias. A characteristic feature of hereditary spherocytosis is the observation of increased mean corpuscular hemoglobin concentration (MCHC), red cell distribution width (RDW), and reticulocyte count, with a mean corpuscular volume (MCV) that may be normal or reduced, sometimes accompanied by varying degrees of anemia. An important aspect to consider is the MCHC/MCV ratio, which, if greater than 0.36, increases the likelihood of hereditary spherocytosis. Biochemical analyses may show an increase in serum bilirubin, predominantly unconjugated, and in lactate dehydrogenase (LDH), along with a decrease in haptoglobin levels.

Compared to other hemoglobinopathies, microcytic hemolytic anemia characterized by the presence of sickle cells, target cells, and Heinz bodies is commonly found. On the other hand, autoimmune hemolytic anemia is distinguished by a positive direct Coombs test; in type II dyserythropoietic anemia, a decrease in reticulocyte count is observed; in pyropoikilocytosis, a marked decrease in MCV is typical, while in congenital elliptocytosis, MCV, MCHC, and LDH values remain normal⁽⁶⁻¹⁰⁾. It should be noted that specific confirmatory tests, such as the osmotic fragility test, are

not feasible in most emergency centers, especially in patients who have received transfusions within the first 48 hours, as these tests may yield false-negative results. Therefore, basing the diagnosis on the clinical suspicion of a hemolytic disease, supported by findings in the complete blood count, becomes a crucial and highly useful tool.

The diagnosis of jaundice and acute abdominal pain represents a significant challenge for emergency physicians, particularly when the patient's condition suggests systemic involvement or the coexistence of other underlying pathologies. In regions of our country, where dengue prevalence is high, and considering the increase in outbreaks reported from 2023 to 2024, initial symptoms such as fever, abdominal pain, anemia, and thrombocytopenia were attributed to this disease. However, the negativity of IgM antibodies for dengue, combined with leukocytosis and a history of jaundice since childhood, prompted a reassessment and deeper analysis of the underlying causes of the clinical presentation⁽¹¹⁾.

The appearance of anemia and abdominal pain in a patient diagnosed with dengue commonly suggests the possibility of a severe form of the disease. However, in individuals with hereditary spherocytosis, infections such as dengue can trigger a hemolytic crisis and present with similar symptoms, such as pallor, jaundice, lower back pain, abdominal pain, and fever. The concurrent appearance of these symptoms makes it essential to carefully differentiate between signs of severe dengue and the effects of a hemolytic crisis^(12,13). In dengue, high levels of transaminases, severe thrombocytopenia, atypical lymphocytes, and polyserositis indicate the severity of the clinical picture. Additionally, a high white blood cell count, above 6000 cells/mm³, has been linked to the progression to dengue shock syndrome in adults.

This situation is particularly concerning in patients with hemolysis, in whom these levels may be frequent and can confuse the diagnosis⁽¹⁴⁾. In dengue, combined NS1 and IgM antibody tests are useful for providing an early diagnosis, usually within the first seven days of illness. However, if these test results are negative and clinical suspicion of dengue persists, based on the local



epidemiology and the patient's symptoms, it is recommended to obtain a second sample during the convalescent phase to perform the IgM test. This method ensures that antibodies can be reliably detected, which can occur up to approximately 12 weeks after infection^(12,15,16). In the presented case, the IgM test was positive on day 12 of the disease, confirming the dengue infection.

Additionally, this patient tested positive for RPR and antibodies against *Treponema pallidum*, which, in an individual never treated for syphilis, indicates the need to initiate treatment with benzathine penicillin. While cases of syphilitic hepatitis in the secondary stage have been reported in 0.2% to 3% of patients with syphilis^(17,18), characterized by a cholestatic pattern with elevated liver enzymes and serological evidence of treponemal infection^(19,20), the positive IgM test for dengue, combined with the presence of severe anemia, thrombocytopenia, and markedly elevated transaminases in a patient without skin rashes, steers the diagnosis away from syphilis.

The positive findings of IgG antibodies for cytomegalovirus, herpes 1 and 2, and *Toxoplasma gondii* also suggest prior exposure to these pathogens, adding complexity to the diagnosis and management of the case.

The treatment administered consisted of intravenous hydration with 0.9% saline solution, administration of paracetamol and morphine for pain control, folic acid, and transfusion support; additionally, oxygen therapy via high-flow cannula was provided. Elective cholecystectomy and an update of the vaccination schedule were considered, and the patient was prepared for a possible splenectomy. The multidisciplinary management strategy adopted in the emergency room, with the collaboration of gastroenterology, hematology, and surgery teams, was crucial in achieving a favorable outcome and avoiding the need for urgent surgical interventions. This case stands out as one of the few reports of spherocytosis

in adults complicated by hemolysis triggered by a prevalent viral infection such as dengue. Lam J⁽²¹⁾ documented this case in 2019, where a patient with hereditary spherocytosis developed secondary hemolysis due to dengue. A similar case was reported by Tatenó Y et al.⁽²²⁾, in a patient with pyelonephritis and jaundice who had not previously been diagnosed with hereditary spherocytosis.

In a patient with a history of cholelithiasis who presents to the emergency room with abdominal pain, it is very important to perform a detailed medical history and a meticulous clinical interpretation of laboratory tests, adapted to local epidemiology, especially in contexts where inadequate follow-up and limited resources may contribute to delayed diagnoses. The presence of jaundice from an early age, the finding of splenomegaly on ultrasound, and changes in the blood count should prompt consideration of causes of abdominal pain originating outside the digestive system. In tropical areas, where diseases like dengue are prevalent, it is crucial to consider these factors as potential triggers for a hemolytic crisis.

CONCLUSION

Abdominal pain can be indicative of an extra-gastrointestinal condition. In this context, it is crucial to recognize that transient anemia or jaundice may sometimes be the only initial signs of previously undiagnosed hereditary spherocytosis. The presence of leukocytosis, which is not characteristic of dengue, should prompt consideration of other diseases in patients with a history of cholelithiasis and jaundice since childhood. Hereditary spherocytosis is a risk factor for cholelithiasis, and hemolysis exacerbated by another underlying pathology, such as dengue, can produce an atypical presentation of abdominal pain in patients presenting to the emergency room, especially if they reside in endemic areas. Conducting complementary studies with this approach in mind is vital to properly guide the diagnosis and management of the patient.

Authorship contribution: JC participated in patient data collection, drafting of the clinical case, introduction, discussion, and conclusions. RA contributed to writing the abstract, discussion, and final review of the case. LM contributed to data collection, images, preparation of the timeline, and results table.

Conflict of interest: The authors declare no conflict of interest.

Received: May 26, 2024.

Accepted: July 31, 2024.

Funding: Self-funded.

Correspondence: Jessica Milagros Calcino Cuela.

Address: Jr. Huiracocha 1770, Jesús María, Lima-Perú.

Telephone: (+51) 912749947

Email: jessica_milcc@hotmail.com

REFERENCES

1. Broder JS, Oliveira J, E Silva L, Belloio F, Freiermuth CE, Griffey RT, Hooker E, et al. Guidelines for Reasonable and Appropriate Care in the Emergency Department 2 (GRACE-2): Low-risk, recurrent abdominal pain in the emergency department. *Acad Emerg Med* 2022;29:526–60. <https://doi.org/10.1111/acem.14495>.
2. Ayala-García R, Rodríguez-Malaver C. Visitas al servicio de emergencia, características de los pacientes atendidos. *Interciencia Médica* 2023;13:26–32. <https://doi.org/10.56838/icmed.v13i4.178>.
3. Brenner DM, Brandt LJ, Fenster M, Hamilton MJ, Kamboj AK, Oxentenko AS, et al. Rare, Overlooked, or Underappreciated Causes of Recurrent Abdominal Pain: A Primer for Gastroenterologists. *Clin Gastroenterol Hepatol* 2023;21:264–79. <https://doi.org/10.1016/j.cgh.2022.09.022>.
4. Wu Y, Liao L, Lin F. The diagnostic protocol for hereditary spherocytosis-2021 update. *J Clin Lab Anal* 2021;35:e24034. <https://doi.org/10.1002/jcla.24034>.
5. Wu Y, Liao L, Lin F. The diagnostic protocol for hereditary spherocytosis-2021 update. *J Clin Lab Anal* 2021;35:e24034. <https://doi.org/10.1002/jcla.24034>.
6. Christensen RD, Yaish HM, Gallagher PG. A Pediatrician's Practical Guide to Diagnosing and Treating Hereditary Spherocytosis in Neonates. *Pediatrics* 2015;135:1107–14. <https://doi.org/10.1542/peds.2014-3516>.
7. Güngör A, Yaralı N, Fettah A, Ok-Bozkaya İ, Özbek N, Kara A. Hereditary spherocytosis: Retrospective evaluation of 65 children. *Turk J Pediatr* 2018;60:264–9. <https://doi.org/10.24953/turkped.2018.03.005>.
8. Bolton-Maggs PHB, Langer JC, Iolascon A, Tittensor P, King M. Guidelines for the diagnosis and management of hereditary spherocytosis – 2011 update. *Br J Haematol* 2012;156:37–49. <https://doi.org/10.1111/j.1365-2141.2011.08921.x>.
9. Liao L, Xu Y, Wei H, Qiu Y, Chen W, Huang J, et al. Blood cell parameters for screening and diagnosis of hereditary spherocytosis. *J Clin Lab Anal* 2019;33:e22844. <https://doi.org/10.1002/jcla.22844>.
10. Ciepela O. Old and new insights into the diagnosis of hereditary spherocytosis. *Ann Transl Med* 2018;6:339–339. <https://doi.org/10.21037/atm.2018.07.35>.
11. Current Year Data (2024). Centers for Disease Control and Prevention; 2024.
12. Tayal A, Kabra SK, Lodha R. Management of Dengue: An Updated Review. *Indian J Pediatr* 2023;90:168–77. <https://doi.org/10.1007/s12098-022-04394-8>.
13. Tejo AM, Hamasaki DT, Menezes LM, Ho Y-L. Severe dengue in the intensive care unit. *J Intensive Med* 2024;4:16–33. <https://doi.org/10.1016/j.jointm.2023.07.007>.
14. Wilson Salazar E. Dengue: hallazgos hematológicos y de imagen. *Rev Medica Sinerg* 2018;3:8–12. <https://doi.org/10.31434/rms.v3i12.160>.
15. Kularatne SA, Dalugama C. Dengue infection: Global importance, immunopathology and management. *Clin Med* 2022;22:9–13. <https://doi.org/10.7861/clinmed.2021-0791>.
16. Tejo AM, Hamasaki DT, Menezes LM, Ho Y-L. Severe dengue in the intensive care unit. *J Intensive Med* 2024;4:16–33. <https://doi.org/10.1016/j.jointm.2023.07.007>.
17. Rubio-Tapia, A., Hujuel, I. A., Smyrk, T. C., & Poterucha, J. J. (2017). Sífilis secundaria emergente que se presenta como hepatitis sífilítica. *Hepatology* (Baltimore, Maryland), 65(6), 2113–2115. <https://doi.org/10.1002/hep.28974>.
18. Tolia, S., Kassem, H., & Capatina-Rata, A. (2017). El gran impostor: La transmición enmascara la coinfección de sífilis y el Virus de la Inmunodeficiencia Humana. *Informes de casos en medicina*, 2017, 1–5. <https://doi.org/10.1155/2017/2481961>.
19. Huang, J., Lin, S., Wan, B., & Zhu, Y. (2018). Una revisión sistemática de la literatura sobre la hepatitis sífilítica en adultos. *Revista de Hepatología Clínica y Traslacional*, 6(3), 1–4. <https://doi.org/10.14218/jcth.2018.00003>.
20. Huang, J., Lin, S., Wang, M., Wan, B., & Zhu, Y. (2019). Hepatitis sífilítica: reporte de un caso y revisión de la literatura. *BMC Gastroenterología*, 19(1). <https://doi.org/10.1186/s12876-019-1112-z>.
21. Lam J and Sze Bing Christopher Sim. Left hypochondrium pain in a dengue in a patient with hereditary spherocytosis, 2019. <https://api.semanticscholar.org/CorpusID:216616279>.
22. Tateno Y, Suzuki R, Kitamura Y. Previously undiagnosed hereditary spherocytosis in a patient with jaundice and pyelonephritis: a case report. *J Med Case Reports* 2016;10:337. <https://doi.org/10.1186/s13256-016-1144-8>.