Rev Inv Vet Perú 2023; 34(4): e24196 https://doi.org/10.15381/rivep.v34i4.24196

#### Comunicación

# Unusual pathologic lesions in a heifer affected by Trueperella pyogenes

## Lesiones patológicas inusuales en una vaquillona afectada por *Trueperella pyogenes*

Fermín Lázaro<sup>1</sup>, Eleonora Morrell<sup>1</sup>, Valeria Scioli<sup>1</sup>, Rosana Malena<sup>1</sup>, Germán Cantón<sup>1</sup>, Nicolás Casamayouret<sup>1</sup>, Andrea Fiorentino<sup>1,2</sup>, Juan Agustín García<sup>1\*</sup>

#### Abstract

Four Hereford heifers of approximately 18 months of age presented nodular formations in the uterus detected by transrectal palpation. This pathology had been previously diagnosed in the herd, which led to the early discarding of 1-2% of heifers per year. *Post mortem* examination in a severely affected heifer revealed multiple abscesses in the pelvic and abdominal cavity associated with the uterus, peritoneum, pre stomachs and liver. Microscopically, the abscesses were characterized by a necrotic center with viable and degenerated neutrophils and necrotic debris, surrounded by a well-defined wall of connective tissue. In addition, multifocal neutrophilic ruminitis associated with acidosis was observed. Intralesional gram-positive bacilli were detected in the abscesses. *Trueperella pyogenes* was isolated from the purulent content. It is assumed that rumen acidosis was the origin of the dissemination and abscess formation of *T. pyogenes* in various tissues, including the uterus.

Key words: cattle, infectious diseases, reproductive pathology, ruminants.

- <sup>1</sup> Instituto de Innovación para la Producción Agropecuaria y el Desarrollo Sostenible (INTA Balcarce-CONICET), Balcarce, Buenos Aires, Argentina
- <sup>2</sup> Facultad de Ciencias Agrarias, Universidad Nacional de Mar del Plata, Balcarce, Buenos Aires, Argentina
- \* E-mail: garcia.juanagustin@inta.gob.ar

Received; December 9, 2022 Accepted for publication: June 18, 2023 Published: 25 de agosto de 2023

©Los autores. Este artículo es publicado por la Rev Inv Vet Perú de la Facultad de Medicina Veterinaria, Universidad Nacional Mayor de San Marcos. Este es un artículo de acceso abierto, distribuido bajo los términos de la licencia Creative Commons Atribución 4.0 Internacional (CC BY 4.0) [https:// creativecommons.org/licenses/by/4.0/deed.es] que permite el uso, distribución y reproducción en cualquier medio, siempre que la obra original sea debidamente citada de su fuente original

#### F. Lázaro et al.

#### RESUMEN

Cuatro vaquillonas Hereford de aproximadamente 18 meses de edad presentaron formaciones nodulares en el útero detectadas por palpación transrectal. Esta patología había sido previamente diagnosticada en el rodeo, lo que llevó al descarte temprano de 1-2% de vaquillonas por año. El examen *post mortem* en una vaquillona gravemente afectada reveló múltiples abscesos en la cavidad pélvica y abdominal asociados al útero, peritoneo, preestómagos e hígado. Microscópicamente, los abscesos se caracterizaron por un centro necrótico con neutrófilos viables y degenerados y restos necróticos, rodeados por una pared bien definida de tejido conectivo. Además, se observó ruminitis neutrofílica multifocal asociada a acidosis. Se detectaron bacilos grampositivos intralesionales en los abscesos. Del contenido purulento se aisló *Trueperella pyogenes*. Se asume que la acidosis ruminal fue el origen de la diseminación y formación de abscesos de *T. pyogenes* en varios tejidos, incluido el útero.

Palabras clave: bovinos, enfermedades infecciosas, patología reproductiva, rumiantes

#### INTRODUCTION

*Trueperella pyogenes* is a Grampositive, non-motile, facultative anaerobe, rodshaped bacterium common habitant of mucus membranes in animals (Jost & Billington, 2005; Santos *et al.*, 2010; Rzewuska *et al.*, 2019). *T. pyogenes* infections occur in wild and domestic animals, and is characterized by the infection of any tissue, mainly associated with abscess formation, causing a reduction in productive performance (Ribeiro *et al.*, 2015; Rzewuska *et al.*, 2019).

In cattle, the liver is the main organ where T. pyogenes-abscesses can be located, generally as a sequela of ruminal acidosis (Amachawadi & Nagaraja, 2016), also reported in kidneys, lungs, subcutaneous tissue and heart (Kleen et al., 2003; Ribeiro et al., 2015; Abdela, 2016; Rzewuska et al., 2019). This bacterium is an important cause of mastitis and metritis (Azawi, 2008; Sheldon & Owens 2017; Zhang et al., 2017), and can lead to sporadic abortions, usually in the middle and final thirds of pregnancy in cattle (Arainga et al., 2003; Anderson, 2007; Costa et al., 2019; Morrell et al., 2019). Uterine abscesses are rare in animals, though more observed in cattle related to local trauma by improper use of instruments during uterine manipulation (Schlafler & Foster, 2016). Herein we describe an outbreak of multiple visceral abscesses caused by *T. pyogenes* in a heifer with atypical presentation in the uterus associated to ruminal acidosis.

#### **CASE DESCRIPTION**

The cluster of cases occurred in a beef cattle breeding farm located in Buenos Aires province, Argentina. Cases were detected in a paddock of 250, ~18 months old Hereford heifers. Four (1.6%) heifers were detected with multiple firm nodular formations in the reproductive tract during trans rectal palpation. Heifers had been grazing pastures until weaning (~8 months old) and then penned with high-grain diet composed of corn silage (20-30%), grain corn (70-80%) and pellet as protein source for another 10 months. Heifers reaching 18 months of age were transrectally palpated for assessing their reproductive development and then sent to an open paddock. During this procedure, uterine nodular formations had been occasionally detected in previous years in about 3 to 5 heifers per year (~1-2%). Later one, the affected heifers were showing a progressive

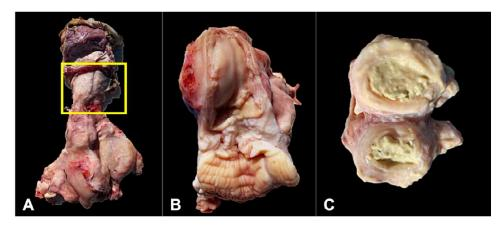

Figure 1. Uterus of an 18-month-old Hereford heifer with multiple visceral abscesses caused by *Trueperella pyogenes*. A) Enlargement of uterine body (yellow frame). B) Rounded intramural formation of 10 cm in diameter at ventral wall of uterine body. C) Cut surface of the intramural abscess, characterized by purulent content surrounding by a thick fibrotic wall

loss of corporal condition, and therefore culled since they were not suitable for reproduction.

One severely affected heifer was euthanized according to the guidelines of the Committee for Care and Use of Experimental Animals of the Instituto Nacional de Tecnología Agropecuaria (INTA) and post mortem examination was carried out. Grossly, an intramural nodular abscess of 10 cm length was present in the ventral wall of the uterine body forming a rounded external bulge (Figures 1A,B), that at cut surface it had a thick fibrotic capsule and contained white viscous material defined as pus (Figure 1C). Similar abscesses were also found attached to the omasum, ruminal serosa, peritoneum and mesoduodenum, varying from 2 to 4 cm of diameter. In the diaphragmatic surface of the liver two 1 cm abscesses with irregular edges surrounding by a thin capsule were observed. The mesenteric (duodenum and jejunum) and hepatic lymph nodes were mostly enlarged and edematous.

Tissue samples including the nodular formations, heart, lung, liver, small and large intestine, lymph nodes, spleen, kidney, rumen, abomasum, central nervous system and uterus were fixed by immersion in 10% neutral buffered formalin and processed by standard techniques to obtain 4-5-µm sections stained with hematoxylin and eosin (HE) for histologic examination. Microscopically, abscesses from uterus and serosa of omasum and rumen were characterized by a central area of necrosis composed of viable and degenerate neutrophils and macrophages admixed with cellular debris, and surrounded by organizing granulation tissue with macrophages, dense collagen and neovascularization (Figure 2A,B).

The liver showed two foci formed by necrotic center with degenerated inflammatory cells (mainly neutrophils) and necrotic debris, surrounded by fibroblasts and macrophages. Additionally, in the mesentery, diffuse inflammatory infiltrate with macrophages, lymphocytes and neutrophils was present. The rumen showed, multifocal marked cytoplasmic vacuolation of epithelial cells of spinous layer, mixed with moderate number of neutrophils forming micro abscesses (Figure 2C), and additionally the mucosa and submucosa had a diffuse mode-

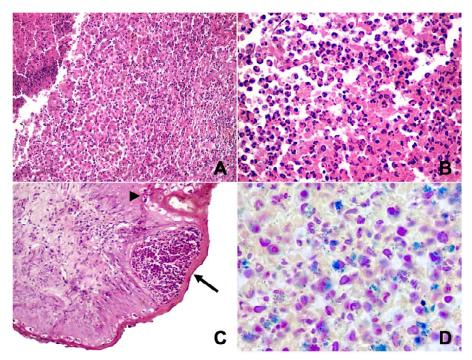

Figure 2. Microscopic lesions in a 18-month-old Hereford heifer with multiple abscesses caused by *Trueperella pyogenes*. A) Abscess from uterus characterized by a central area of necrosis composed of viable and degenerate neutrophils and macrophages admixed with cellular debris (left), surrounded by organizing granulation tissue with macrophages, dense collagen and neovascularization (right) H&E. B) Higher magnification for detail of abundant neutrophils admixed with cellular debris. H&E. C) Ruminal mucosa with micro abscess composed of neutrophils in stratum spinous (dark arrow) and multifocal marked cytoplasmic vacuolation of epithelial cells of spinous layer (arrowhead). H&E. D) Abundant clusters of Gram-positive short rods from uterine abscess

rate infiltrate of neutrophils. Hepatic and mesenteric lymph nodes had depletion of the germinative centers and showed subcapsular moderate infiltrate composed by macrophages and lymphocytes. Other organs did not present relevant lesions. Direct Gram stain from several tissues (uterine, serosal and liver abscesses), showed clusters of Gram-positive short rods (Figure 2D).

From bacteriological culture, sterile samples of lymph nodes and purulent content of abscesses from uterus and ruminal serosa were collected and inoculated onto Columbia blood agar. After 24 h at 37 °C under aerobic conditions, very small beta hemolytic colonies developed and gram-positive bacilli and coccobacilli were observed by Gram staining. Colonies were identified as *T. pyogenes* by phenotypic and biochemical characteristics (Rogovskyy *et al.*, 2018).

## DISCUSSION

In this report, clinical, pathological and bacteriological findings confirm the occurrence of multiple abscesses by *T. pyogenes*. Abscesses were present in 1.6% of the animals. This occurrence is lower compared with a previous report in which 2 to 20% of cattle from a feedlot were affected with liver abscesses (Tadepalli *et al.*, 2009). *T. pyogenes* is a commensal bacterium of skin and mucous membranes. During episodes of ruminal acidosis, the bacteria could gain access via bloodstream and spread to the liver, causing abscesses (Nagaraja & Chengappa, 1998; Sheldon & Owens, 2017; Tadepalli *et al.*, 2009; Rzewuska *et al.*, 2019).

In this case, the high concentrate diet after calving, could led to acidosis and rumenitis facilitating the entry of *T. pyogenes* and the dissemination of the bacteria via bloodstream to several tissues causing secondary abscesses (Nagaraja & Chengappa. 1998; Plaizier *et al.*, 2009; Amachawadi & Nagaraja, 2016). Disseminated abscessation by *T. pyogenes* has also been diagnosed in goats and sheep affecting various tissues, suggesting hematogenous spread after immunosuppression related to stress factors (Dughaym, 2004; Lin *et al.*, 2010; Ribeiro *et al.*, 2015).

Hematogenous spread from the gut is a common route of transmission of several infectious microorganisms which can affect, among others, the uterus provoking metritis in cows (Jeon et al., 2017). T. pyogenes is considered an important uterine pathogen in postpartum infections of cows causing metritis and endometritis (Sheldon & Owens, 2017; Zhang et al., 2017; Rzewuska et al., 2019) which can lead to late term abortions (Arainga et al., 2003; Anderson, 2007; Costa et al., 2019; Morrell et al., 2019). Reproductive infection by T. pyogenes is associated to superficial inflammation of the endometrium and occasionally extending to stromal layer (Bicalho et al., 2012; Ribeiro et al., 2015; Zhang et al., 2017). In this context, T. pyogenes can act either as primary agent or synergistically with other bacterial pathogens (Bacteroides, Porphyromonas and Fusobacterium); however, the formation of uterine abscesses is uncommon (Schlafer & Foster, 2016; Sheldon & Owens, 2017; Rzewuska et al., 2019).

In cattle, uterine abscesses are associated to improper uterine manipulation involving instruments such as insemination pipettes and uterine catheters, located in the dorsal wall of the uterine body (Schlafer & Foster, 2016; Sachuk *et al.*, 2020). In this report, the abscess was in the ventral wall of the uterine body and no uterine manipulation was carried out before, discarding a local trauma as well as postpartum contamination given their non-pregnant status.

### CONCLUSIONS

- This report describes the presence of nodular formations in the uterus of four heifers, which were detected during transrectal palpation. This could be the result of a possible bacterial dissemination from rumen due to acidosis after high grain diet consumption.
- In one of the affected animals, these lesions were characterized as abscesses being *T. pyogenes* isolated. Though, only one heifer of the outbreak was studied, the similarity of the uterine lesions in the remaining heifers suggests that *T. pyogenes* may be involved as well as other opportunistic agents.

### References

- 1. *Abdela N. 2016.* Sub-acute ruminal acidosis (SARA) and its consequence in dairy cattle: a review of past and recent research at global perspective. Achiev Life Sci 10: 187-196. doi: 10.1016/j.als.2016.11.006
- Amachawadi RG, Nagaraja TG 2016. Liver abscesses in cattle: a review of incidence in Holsteins and of bacteriology and vaccine approaches to control in feedlot cattle. J Anim Sci 94: 1620-1632. doi: 10.2527/jas2015-0261

- Anderson ML. 2007. Infectious causes of bovine abortion during mid to late gestation. Theriogenology 68: 474-486. doi: 10.1016/j.theriogenology.-2007.-04.001
- 4. Arainga RM, Sandoval NC, Zacarias ER, Rivera HG. 2003. Actinomyces pyogenes causando o aborto em bovinos. Rev Inv Vet Perú 14: 86-88.
- Azawi OI. 2008. Postpartum uterine infection in cattle. Anim Reprod Sci 105: 187-208. doi: 10.1016/j.anireprosci.-2008.01.010
- 6. Bicalho MLS, Machado VS, Oikonomou G, Gilbert RO, Bicalho RC. 2012. Association between virulences factors of Escherichi coli, Fusobacterium necrophorum, and Arcanobacterium pyogenes and uterine diseases if dairy cows. Vet Microbiol 157: 125-131. doi: 10.1016/j.vetmic.2011.-11.034
- 7. Costa LS, Snel G, Cristo TG, Riberito LR, Furlan LV, Camargo GB, Driemeier D, et al. 2019. Trueperella pyogenes como causa de aborto em uma vaca: relato de caso. Arq Bras Med Vet Zoo 71:1950-1954. doi: 10.1590/1678-4162-10755
- Dughaym AMA. 2004. Isolation of Serratia, Arcanobacterium and Burkholderia species from visceral and cutaneous abscesses in four emaciated ewes. Vet Rec 155: 425-426. doi: 10.1136/vr.155.14.425
- 9. Jeon SJ, Cunha F, Vieira-Neto A, Bicalho RC, Lima S, Bicalho ML, GalvaÞo KB. 2017. Blood as a route of transmission of uterine pathogens from the gut to the uterus in cows. Microbiome 5: 109. doi: 10.1186/s40168-017-0328-9
- 10. Jost BH, Billington, SJ. 2005. Arcanobacterium pyogenes: molecular pathogenesis of an animal opportunist. Antonie van Leeuwenhoek 88: 87-102. doi: 10.1007/s10482-005-2316-5

- 11. Kleen JL, Hooijer GA, Rehage J, Noordhuizen JPTM. 2003. Subacute ruminal acidosis (SARA): a review. J Vet Med A 50: 406-414. doi: 10.1046/j.1439-0442.2003.00569.x
- 12. Lin CC, Chen TH, Shyu CL, Su NY, Chan JPW. 2010. Disseminated abscessation complicated with bone marrow abscess caused by Arcanobacterium pyogenes in a goat. J Vet Med Sci 72: 1089-1092. doi: 10.1292/jvms.09-0540
- 13. Morrell EL, Campero CM, Cantón GJ, Odeón AC, Moore DP, Odriozola E, Paolicchi F, et al. 2019. Current trends in bovine abortion in Argentina. Pesqui Vet Brasil 39: 12-19. doi: 10.1590/ 1678-5150-PVB-5668
- *14. Nagaraja TG, Chengappa MM. 1998.* Liver abscesses in feedlot cattle: a review. J Anim Sci 76: 287-298. doi: 10.2527/1998.761287x
- 15. Plaizier JC, Krause, DO, Gozho GN, McBride BW. 2009. Subacute ruminal acidosis in dairy cows: the physiological causes, incidence and consequences. Vet J 176: 21-31. doi: 10.1016/ j.tvjl.2007.12.016
- 16. Ribeiro MG, Risseti RM, Bolaños CAD, CAffaro KA, de Morais ACB, Lara GHB, Zamprogna TO, et al. 2015. Trueperella pyogenes multispecies infections in domestic animals: a retrospective study of 144 cases (2002 to 2012). Vet Quart 35: 82-87. doi: 10.1080/01652176.2015.1022667
- 17. Rogovskyy AS, Lawhon S, Kuczmanski K, Gillis DC, Wu J, Hurley H, Rogovska YV, Konganti K, Yang CY, Duncan K. 2018. Phenotypic and genotypic characteristics of Trueperella pyogenes isolated from ruminants. J Vet Diagn Invest 30: 348-353. doi: 10.1177/ 1040638718762479
- 18. Rzewuska M, Kwiecien E, Chrobak-Chmiel D, Kizerwetter-Swida M, Stefanska I, Gierynska M. 2019. Pathogenecity and virulence of Truepe-

*rella pyogenes*: a review. Int J Mol Sci 20: 2737. doi: 10.3390/ijms20112737

- 19. Sachuk RM, Stravsky YS, Katsaraba OA, Horiuk VV, Zhyhalyuk SV. 2020. Features of diagnostics and treatment of uterine abscess in cows. SCIVP 21: 175-182. doi: 10.36359/scivp.2020-21-1.23
- 20. Santos TMA, Caixeta LS, Machado VS, Rauf AK, Gilbert RO, Bicalho RC. 2010. Antimicrobial resistance and presence of virulence factor genes in Arcanobacterium pyogenes isolated from the uterus of postpartum dairy cows. Vet Microbiol 145: 84-89 doi: 10.1016/j.vetmic.2010.03.001
- 21. Schlafer DH, Foster RA. 2016. Female genital system. In: Maxie MG (ed). Jubb, Kennedy and Palmer's pathology of domestic animals. 6<sup>th</sup> ed. Vol. 3. Elsevier. p 389-393..

- 22. Sheldon IM, Owens SE. 2017. Postpartum uterine infection and endometritis in dairy cattle. Anim Reprod 14: 622-629. doi: 10.21451/1984-3143-AR1006
- 23. Tadepalli S, Narayanan SK, Stewart GC, Chengappa MM, Nagaraja TG, 2009. Fusobacterium necrophorum: a ruminal bacterium that invades liver to cause abscesses in cattle. Anaerobe 15: 36-43. doi: 10.1016/j.anaerobe.2008.-05.005
- 24. Zhang D, Zhao J, Wang Q, Liu Y, Tian C, Zhao Y, Yu L, Liu M. 2017. *Trueperella pyogenes* isolated from dairy cows with endometritis in Inner Mongolia, China: tetracycline susceptibility and tetracycline-resistance gene distribution. Microb Pathogenesis 105: 51-56. doi: 10.1016/j.micpath.2017.02.010